Clinical Cases - 1



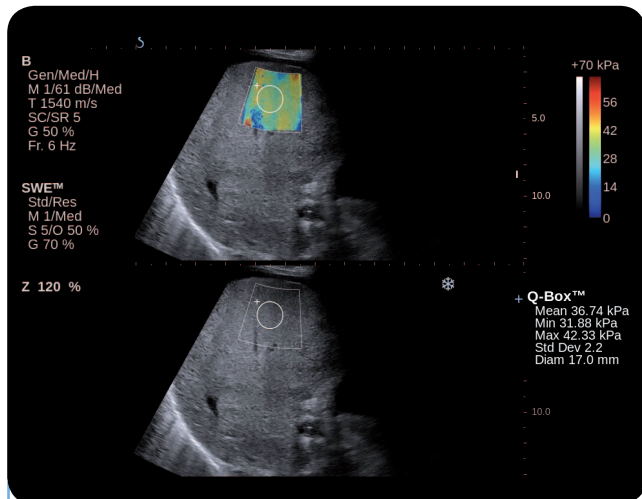

Liver : F3 Fibrosis with ascites



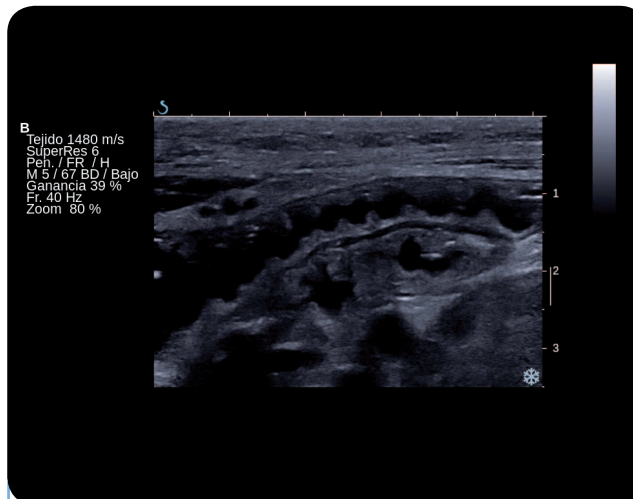

Intestine : Crohn's disease



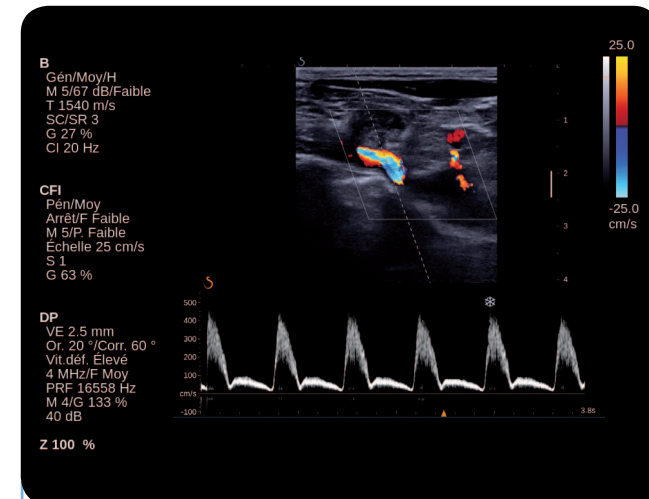

Vascular : Popliteal artery stenosis



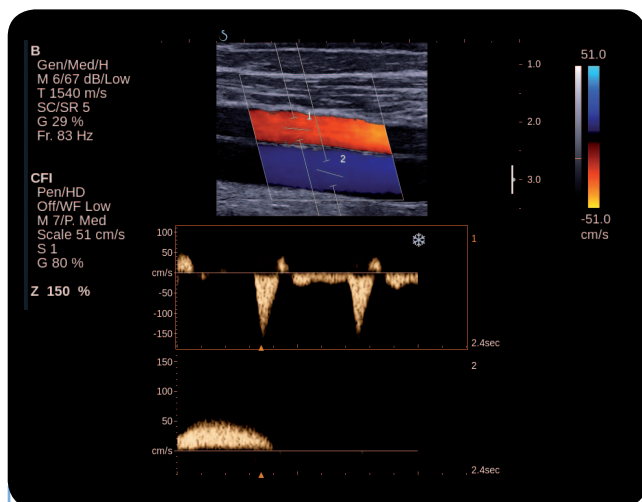

Vascular : Femoral artery and vein (UltraFast™ Doppler)



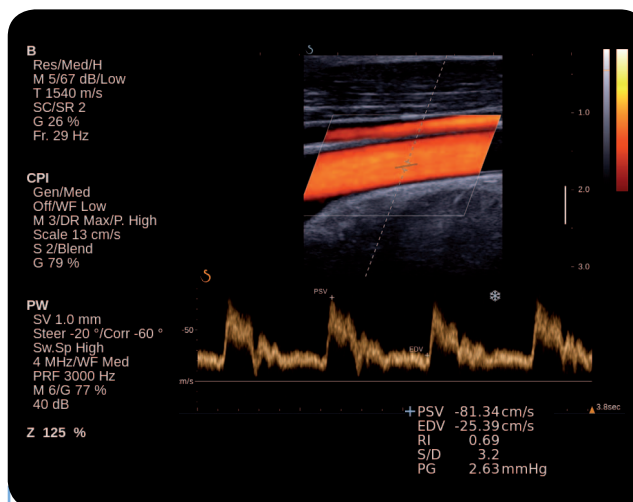

Carotid : Normal common carotid artery flow profile



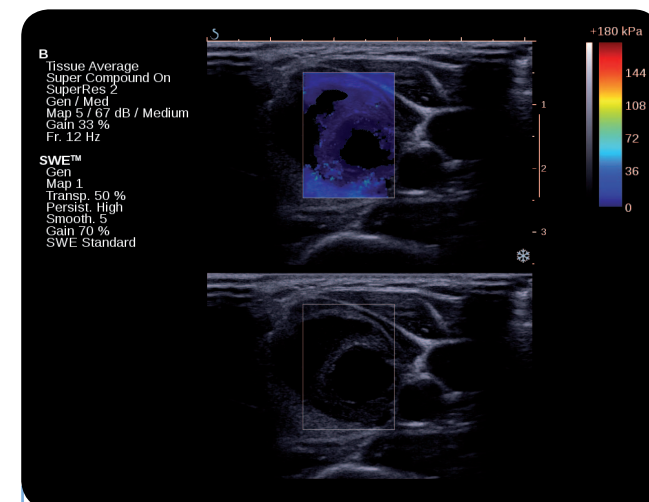

Thyroid : Benign coalescent cystic nodules



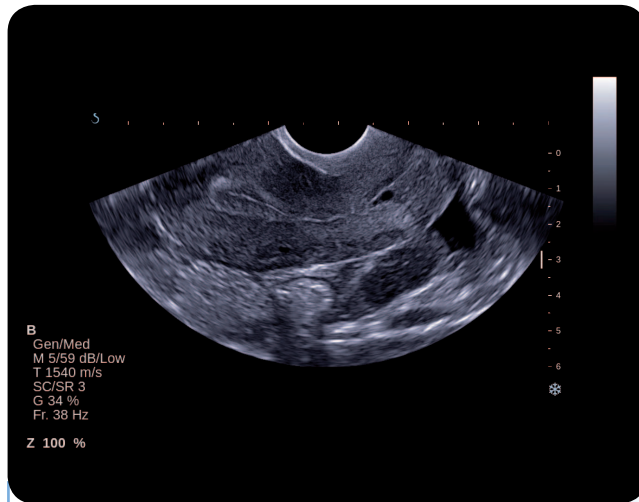

GYN : Normal uterus (sagittal view) with endometrial canal



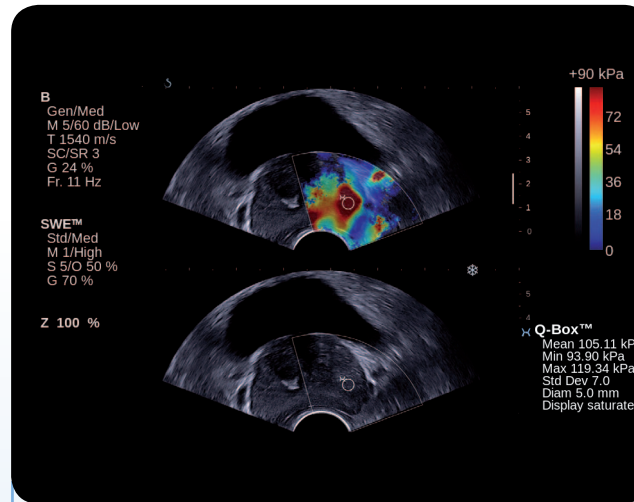

Prostate : Cancer



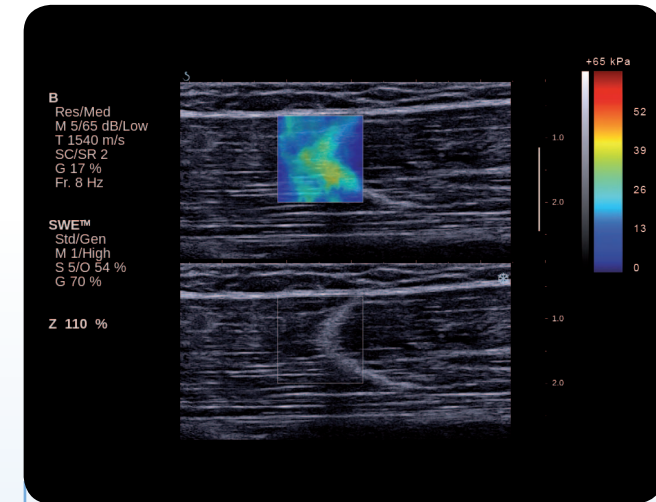

MSK : Biceps femoris muscle injury



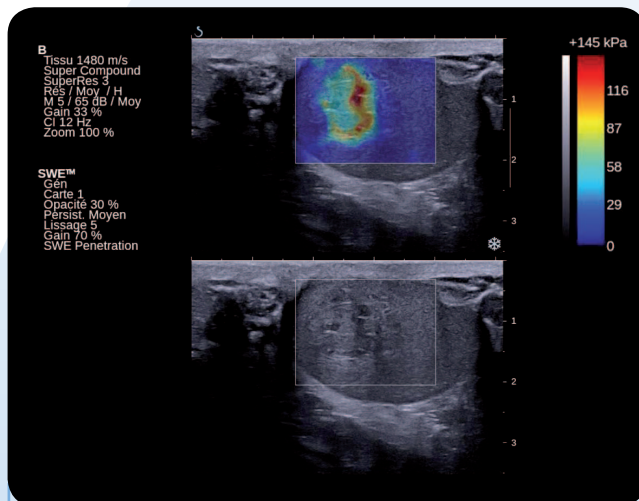

Scrotum : Benign Leydig cell tumor



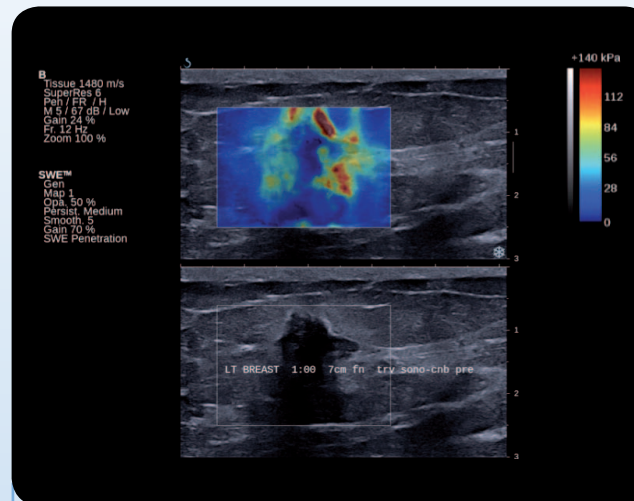

Breast : Invasive ductal carcinoma - Grade III



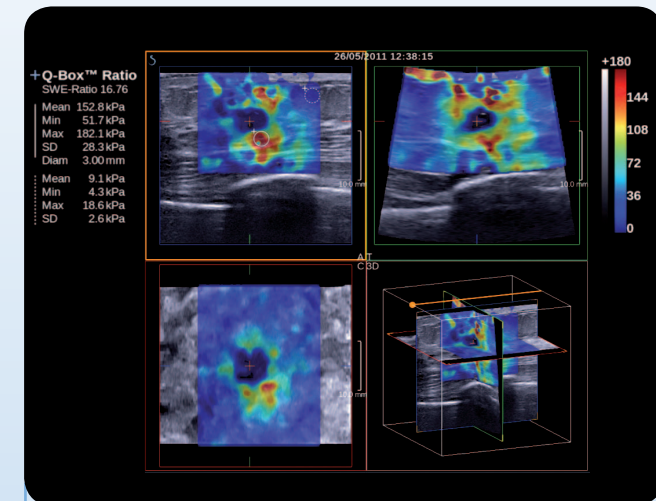

3D Breast : Invasive ductal carcinoma